



Care for
appetite
foundation



भारत सरकार

GOVERNMENT OF INDIA



सुरेन्द्र साह

Surendra Sah

जन्म तिथि/ DOB: 01/01/1994

पुरुष / MALE



4146 7187 5613

मेरा आधार, मेरी पहचान



भारतीय विशिष्ट पहचान प्राधिकरण

Unique Identification Authority of India

पता:

द्वारा: सुरेंद्र साह, गुठनी पश्चिमी, गुठनी, सिवान,
बिहार - 841435

Address:

C/O: Surendra Sah, Guthani Paschimi, Guthani, PO:
Guthni, DIST: Siwan,
Bihar - 841435



8747 4634 6955

VID : 9176 9470 3890 9920

1947

help@uidai.gov.in

www.uidai.gov.in

Details as on: 03/10/2025



भारत सरकार
Government of India



भारत आधार

Aadhaar no. issued: 08/09/2025



सोनामती कुमारी

Sonamati Kumari

जन्म तिथि/DOB: 2022

महिला/ FEMALE

यह आधार 5 वर्ष की उम्र तक ही वैध है

आधार पहचान का प्रमाण है, नागरिकता या जन्मतिथि का नहीं।

इसका उपयोग सत्यापन (ऑनलाइन प्रमाणीकरण, या व्यूआर कोड/ ऑफ़लाइन एक्सएमएल की स्कैनिंग) के साथ किया जाना चाहिए।

Aadhaar is proof of identity, not of citizenship or date of birth. It should be used with verification (online authentication, or scanning of QR code / offline XML).

8747 4634 6955



भारतीय विशिष्ट पहचान प्राधिकरण
UNIQUE IDENTIFICATION AUTHORITY OF INDIA

पता:

S/O:-मुंशी साह, ग्रम
गुठनी, गुठनी, सिवान,
बिहार-841435

Address:

S/O:- Munshi Sah, Villagh
Guthani, Guthani, Siwan
Bihar-841435

4146 7187 5613

ब० रो० वि० कार्ड
O.P.D. Card

डा० राजेन्द्र प्रसाद नेत्र विज्ञान केन्द्र
अ० भा० आयु० सं०, नई दिल्ली - 110029

Dr. Rajendra Prasad Centre for Ophthalmology

दृष्टि



नेत्र अमृत्य उपहार है
जो आप ही दे सकते हैं

अनुभाग व दिन
Section and Day VI
बुधवार व शनिवार
Wednesday & Saturday

कमरा नंबर
Cabin No.



UHID: 108573783

ABHA:

Dept No: 20250050103972

सोनामती सोनामती / SONAMATI

S/O SURENDRA
3Y 11D / M पुरुष

GUTHANI DIST SIWAN, BIHAR, INDIA

Mob: 9781022154
Follow Up Patient

General Rs 0

संख्या / Queue 10

कमरा / Room: 41

Unit-VI
RPC OPD

Dr. M. Vanathi

WED, SAT
बुध, शनि



Registration time:
10/09/2025 09:03:26 AM

का एकक

Katesh's Unit

आयु
Age

पता
Address

DIAGNOSIS

उपचार Treatment

10 SEP 2025

Care for
appetite
foundation

To take date for today's
RB. closure

RPD Courtney

Pt has (R) missing bleed

Adv

NRC Monday 10:30am
Ward (1A)

(R) - Eld Doctor (3)

कृपया इस कार्ड को सुरक्षित रखें तथा अस्पताल में दिखाने के समय हर वक्त साथ लायें।

Kindly keep this Card safely and bring it on your follow-up visits.

1. धूम्रपान निषेध 2. कूड़ा कर्कट केवल कूड़ेदान में ही डालें 3. थूकिये नहीं

1. No Smoking

2. Use Dustbin

3. No Spitting



अ० भा० आ० सं० अस्पताल / A.I.I.M.S. HOSPITAL



बाल चिकित्सा विभाग

UHID: 108573783

कमरा / Room
C-211

Queue /
संख्या N3
Unit-I, PGSC PAEDS.

Patient Department
PROHIBITED IN HOSPITAL PREMISES

OPR-6

सोनमती सोनमती / SONAMATI
SONAMATI

S/O SURENDRA
3Y 1M 17D / M(पुरुष)
GUTHANI DIST SIWAN, BIHAR, INDIA

Ph: 9781022154 General Rs. 0
New Patient



Reporting: 02:48:17
16/10/2025

ब०रो०वि० पंजीकृत सं० / O.P.D. Regn. No.

पता / Address

आयु
Age

निदान / Diagnosis

16/10/25

40 FORB - RE

दिनांक / Date

उपचार / Treatment

LC1710252236

108573783



Mr SONAMATI SONAM...

Care for
appetite
foundation

Re discussion

Large T2 Intense lesion

Extrascleral Extension (+)

ON + Intra orbital & orbital segment (+)

UBC
103/11680 2247
2410
new T2-S

FORB → LP

plan

(1)

CSF + Bm A + B12 Bm Bx.

(2)

PET

(3) HIV grade (1)

(4) Anti HbS

HDCT tumor

Dr. VISHAKH VARSHNEY
SR Pediatric Oncology
Dept of Paediatrics
AIIMS, New Delhi



Pradhan Mantri Jan Arogya Yojana
PM-JAY
इस योजना के तहत आप भी बीमा कर सकते हैं
(pmjay.gov.in)

CLEAN AND GREEN AIIMS / एम्स का यही संकल्प, स्वच्छता से काया कल्प

अंगदान-जीवन का बहुमूल्य उपहार / ORGAN DONATION - A GIFT OF LIFE

O.R.B.O., AIIMS, 26588360, 26593444, www.orbo.org Helpline - 1060 (24 hrs service)



My Hospital
meraapatal.nhp.gov.in

Advise:

- ✓. CBC/HF/UF - Smart lab - BI
- . HRS discussion in RC.
- Date for Mutantative work-up
- CSF
- BMA + BIL BMBx } Day care.

→ WB-PET

• HIV 1st & 2nd HBsAg Anti HCV - Smart lab.
Gated 2nd ART CENTRE

• NIV in PCSC at 2PM on 16/10/2015 at 2PM


Shivani
SR



डॉ० जगदीश प्रसाद मीना
Dr. Jagdish Prasad Meena
अवर आचार्य / Additional Professor
बाल चिकित्सा अस्पताल / Pediatric Oncology
बाल चिकित्सा विभाग / Dept. of Pediatrics
आर्य समाज, नई दिल्ली-29/ALLMS, New Delhi-29

Care for appetite foundation



प्रयोगशाला चिकित्सा विभाग
Department of Laboratory Medicine
अखिल भारतीय आयुर्विज्ञान संस्थान, नई दिल्ली
All India Institute of Medical Sciences, New Delhi



UHID:	108573783	Sex:	Male
Patient Name:	Mr SONAMATI SONAMATI	Sample Received Date:	13-Oct-2025 18:40 PM
Age:	3Y 1m	Department:	R. P. Centre (Eye Centre)
Reg Date:	13-Oct-2025 18:40 PM	Sample Collection Date:	13-Oct-2025 18:25 PM
Recommended By:	Dr. Pradeep Venkatesh	Sample Details:	L1113102502287
Lab Sub Centre:	SMART Lab, New RAK OPD	Lab Reference No:	2516611389

Report

HEMATOLOGY

Test Name (Methodology)	Result	UOM	Bio. Ref. Interval
Sample Type: EDTA Whole Blood			
Hb (SLS-photometry)	10.30	g/dL	11.0 - 14.0
Hematocrit (Direct Measure)	32.20	%	34 - 40
RBC count (Impedance)	4.44	$10^6/\mu\text{L}$	4.0 - 5.2
WBC count (Fluo. flow cytometry)	11.08	$10^3/\mu\text{L}$	5.0 - 15.0
Platelet count (Impedance)	247.00	$10^3/\mu\text{L}$	200 - 490
MCV (Calculated)	72.50	fL	75 - 87
MCH (Calculated)	23.20	pg	24 - 30
MCHC (Calculated)	32.00	g/dL	
RDW-CV (Calculated)	17.80	%	11.6 - 14
Neutro (Fluo. flow cytometry)	21.70	%	30-50%
Lympho (Fluo. flow cytometry)	60.20	%	29-65%
Eosino (Fluo. flow cytometry)	12.30	%	1-4%
Mono (Fluo. flow cytometry)	5.50	%	2-10%
Baso (Fluo. flow cytometry)	0.30	%	0-1%
NRBC	0	%	
Neutro - Abs (Calculated)	2.41	$10^3/\mu\text{L}$	1.5-8.0
Lympho - Abs (Calculated)	6.67	$10^3/\mu\text{L}$	6.0-9.0
Eosino - Abs (Calculated)	1.36	$10^3/\mu\text{L}$	0.1 - 1.0
Mono - Abs (Calculated)	0.61	$10^3/\mu\text{L}$	0.2 - 1.0
Baso - Abs (Calculated)	0.03	$10^3/\mu\text{L}$	0.02 - 0.1

Care for

-----End of Report-----

appetite

foundation

Dr. Sudip Kumar Datta
(MD Biochemistry)

Dr. Tushar Sehgal DM
(Hematopathology)

Dr. Suneeta Meena
(MD Microbiology)

Dr Tushar Sehgal DM
(Hematopathology)
13-Oct-2025 20:03

Attention: Please collect samples by following the correct procedure. Manual opening of cap and filling it must be avoided strictly. Lab reports are subjected to pre-analytical errors due to inappropriate patient preparation, phlebotomy practices, storage and transport. Please inform SMART Lab in case of any discrepancies with the expected results on the same day on Ext.no. 7004/7005

ब० रो० वि० कार्ड O.P.D. Card

डा० राजेन्द्र प्रसाद नेत्र विज्ञान केन्द्र
अ० भा० आयु० सं०, नई दिल्ली - 110029



नेत्र अमृत्य उपहार है
जो आप ही दे सकते हैं

अनुभाग व दिन
Section and Day **VI**
बुधवार व शनिवार
Wednesday & Saturday

कमरा नंबर
Cabin No.

UHID: 108573783
ABHA:

संख्या / Queue 5
कमरा / Room: 142
Unit-VI
Ocular oncology
Dr. SR/JR OC-VI- R.142 B

Dep't No: 20250050103972
Clinic No: 2025/00/290

रोगी नाम/सोनामती / SONAMATI

SURENDRA
36D / M पुरुष
G JTHANI DIST SIWAN, BIHAR, INDIA

Regd No: 9781022154 General Rs 0
New Patient

Registration time:
16/09/2025 12:34:39 PM

क्लिनिक का एकक

Dr. Venkatesh's Unit

लिंग Sex	आयु Age	पता Address
F	8yrs	

DATE ☐ DIAGNOSIS

उपचार Treatment

15/09/25
C/S New Oncology Clinic Unit VI
(RC) Retinoblastoma (CC) WNL

Care for
appetite
foundation

(RC) Use for RC
decrease vit/wt in
VC to collection
? RB.

- NRC discussion to meet plan on
Monday Rm (53) at 9AM

- Date for EVA (staging).

कृपया इस कार्ड को सुरक्षित रखें तथा अस्पताल में दिखाने के समय हर वक्त साथ लायें।

Kindly keep this Card safely and bring it on your follow-up visits.

- धूम्रपान निषेध
- कूड़ा कर्कट केवल कूड़ेदान में ही डालें
- थूकिये नहीं
- No Smoking
- Use Dustbin
- No Spitting



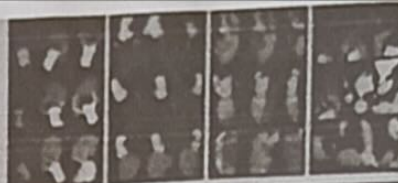

Patient Name: BABY SONAMATI	Center Name: A S HEALTH SQUARE
Age / Sex: 3 Y / F	Referred By: AIIMS
Patient ID: 56333	Date: 10/09/2025

CEMRI BRAIN WITH ORBIT

MR IMAGING OF BILATERAL ORBITAL REGION WAS PERFORMED ON A 1.5 T MR SYSTEM USING STIR, T1W AND T2W SECTIONS IN AXIAL AND CORONAL PLANES AND CORRELATED WITH T2W SAGITTAL OBLIQUE IMAGES. ADDITIONAL, AXIAL T2 & FLAIR IMAGES OF BRAIN WERE OBTAINED. POST GAD T1 WEIGHTED FS IMAGES WERE OBTAINED IN MULTIPLE PLANES.

ORBIT:

The study reveals well defined lobulated right intraocular mass lesion in posterior segment arising from retina. The lesion is involving vitreous. No extraocular extension is seen. The lesion appears hyperintense on T1W images and hypointense on T2W images with respect to vitreous. Post gadolinium lesion shows intense homogeneous enhancement. The lesion measures 1.2 x 2.0 cm. There is thickening of sclera. There is associated subretinal hemorrhage.

There is involvement of right optic nerve seen over a length of 2.5 cm.

Left eyeball is normal. Left optic nerve shows normal signal intensity and contours.

Bilateral extra-ocular muscles, intraconal and extraconal spaces show normal MR morphology with no evidence of any obvious focal signal alteration or collection apparent at present on the available MR images.

Retro-ocular space and fat planes are preserved.

Optic chiasma appears normal in contours and signal intensity. Bilateral cavernous sinuses appear normal.

BRAIN:

The study reveals no significant focal lesion in the brain. The cerebral parenchyma shows normal signal characteristics. Myelination pattern of the brain is normal.

No evidence of restricted diffusion noted. The basal ganglia, thalami and internal capsules appear normal.

The mid-brain, pons and medulla appear normal. The cerebellum appears normal.

The ventricular system appears normal. The septum is in mid line. The sulci, fissures & basal cisterns appear normal.



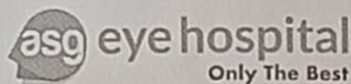

Registered Office
ASG HOSPITAL PRIVATE LIMITED
 PLOT NO 1, SHYAM NAGAR,
 POL LINK ROAD, JODHPUR, RAJASTHAN, INDIA,
 342001
 CIN NO. U85110RJ2007PTC025459

ASG HOSPITAL PRIVATE LIMITED
 Swadha Sharda Complex, Saguna Khagaul Road, Near
 Canara
 Bank, Danapur, Patna, Bihar, 801503, GST: 10AAHCA2937J1ZX
 Contact No. 8875022334
 URL : www.asgeyehospital.com
 Email : patnadanapur@asgeyehospital.com

Bill Of Supply (OP BILLING)

Token No. 113

UH ID No.	PTDP-69482	Bill Date	17/Aug/2025
Patient Name	BABY SONAMATI KUMARI	Bill No.	PT2/26/HO/012409
Mobile No.	7250389154	Payor	CASH PATIENT
Patient GST No.		Doctor Name	DR. PRIYANKA PRJAPATI (HN-16231)
Place of Supply	Patna		
Address	GHATHANI SIWAN		
Age / Gender	2 Yrs / F		

Service Name	SAC Code	Unit	Unit Rate	Discount	Total
USG -One Eye	999312	1	1400.00	0.00	1400.00

Net Amount In (Words) Rupees One Thousand Four Hundred Only.

Gross Amount	1400.00
Discount	0.00
Paid Amount	1400.00

Receipt Date	Receipt No	Pay Mode	Amount
17/Aug/2025	PT2/REC/26/004182	Cash	1400

Patient / Attendant

Prepared by

MANSHI KUMARI

FOR : ASG HOSPITAL PRIVATE LIMITED



**Care for
 appetite
 foundation**

दिनांक - Date

उपचार - Treatment

(22) (BE) USG for PSE
(to look for (RE)
? RB calcification.
? VA ? RD
Due VHLVE in eye VC
calcification ? HSC
guy Anthon

(33) To see de lousi phase

Care for appetite foundation

LE
Feed Am-T
and HART
Feed Dohet 0.57-
Might

MRI orbit & Brain

Contrast - in axial / sagittal
& Coronal

New for MRI & MRI film
Room 53

नेत्र ईश्वरीय सर्वश्रेष्ठ उपहार है जिनका मनुष्य जीवन में दान करना परमश्रेष्ठ है।
इनकी पूर्ण रक्षा कीजिए ताकि ये आपकी रक्षा कर सकें।

Eyes are God's most precious gift to man kind and eye donation is the most noble deed.

Take full care of them so that they can take care of you.

RB Clinic & Eye Hospital → 1428

CIDU Braj R Seth

① to do BMA + Bz + CSF
on 17/10/25

② give protocol

③ give HD CV on 17/10/25

Wt = 10.4 kg.
Height = 84.5 cm

24/10/25

CORB

Due for BMA + B/L Biopsy + CSF
appointment was given but child reviewed for
results for clono + BM procedure

Re date ① BM + B/L Biopsy + CSF - 27/10/25

② HD CV protocol date 28/10/25

③ to CBC / RFT / U/T

④ Review in OPD on 25/10/25

Care for
appetite
foundation

Nikita
Dr. NIKITA SINGH
SR Pediatrics Oncology
Dept. of Pediatrics Oncology
AIIMS, New Delhi

ब० रो० वि० कार्ड O.P.D. Card

दृष्टि

अनुभाग व दिन
Unit and Day
वार व शनिवार
Day & Saturday

कमरा नंबर
Cabin No.

डा०
अ०
Dr. R
A.I.I.M
यू०एच
UHID

UHID: 108573783
ABHA:
Dept No: 20250050103972
सोनामती सोनामती / SONAMATI
S/O SURENDRA
3Y 1M 12D / M पुरुष
GUTHANI DIST SIWAN, BIHAR, INDIA
Mob: 9781022154
Follow Up Patient

संख्या / Queue 27
कमरा / Room: 41
Unit-VI
RPC OPD

Dr. M Venet

WED SAT
बुध शनि

Registration time:
11/10/2025 11:03:48 AM

General Rs. 0

Unit

पता
Address

नाम

दिनांक
DATE

निदान
DIAGNOSIS

उपचार Treatment

Care for
appetite
foundation

Go see Dr Bhavse please (22)

Handwritten signature

Please accommodate in Dharamshala
for 2 days

NRE Mondays
see Ward (1A)
10:30 am

डॉ. नैनीतारा / Dr. NAINITARA
ऑफिस इन्चार्ज / Senior Resident
डॉ. राजेश कुमार बेर बिज्ञान केन्द्र
Director for Ophthalmic Sciences
11/10/2025 11:03:48 AM

कृपया इस कार्ड को सुरक्षित रखें तथा अस्पताल में दिखाने के लिए हर वक्त साथ लायें।

Kindly keep this Card safely and bring it on your follow-up visits.

- धूम्रपान निषेध 1. No Smoking
- कूड़ा कर्कट केवल कूड़ेदान में ही डालें 2. Use Dustbin
- थूकिये नहीं 3. No Spitting

C.K. 111870 P.O.D
CK 109840 R.P.C



अ० भा० आ० सं० अस्पताल / A.I.I.M.S. HOSPITAL
बहिरंग रोगी विभाग / Out Patient Department



अस्पताल के अन्दर धूम्रपान मना है / SMOKING IS PROHIBITED IN HOSPITAL PREMISES

रा. वात चिकित्सा विभाग.
ए. UHID: 1085737E3
वि. QR Code
Dept No: 20250030028735
सोनामती सोनामती / SONAMATI
SONAMATI
S/O SURENDRA
3Y 2M 0D / M/(पुरुष)
GUTHANI DIST SIWAN, BIHAR, INDIA
Ph: 9781022154 General Rs. 0
Follow Up Patient

कमरा / Room
C-211
Queue / संख्या
F2
Unit-I, PCSC PAEDS,

OPR-6

रोगी पंजीकृत सं० / O.P.D. Regn. No.

आयु
Age

पता / Address

निदान / Diagnosis

(R) EORB.

दिनांक / Date

उपचार / Treatment

15
10-7-13

Planned for Metastatic work up
from MCH-DC on 17/10/25 and
27/10/25 and i.v chemo but
defaulted / came late due to
societal reasons.

MRC discussion → RE involvement
(MRI of 10/09/25) Tumor in Tennon's
space
areas of scleral
Breach (+)

Red Onco RC → Large T₂ Intense lesion
Extrascleral extension
ON + Intracranial &
distal segment
EORB (+)



CLEAN AND GREEN AIIMS / एम्स का यही संकल्प, स्वच्छता से काया कल्प

अंगदान-जीवन का बहुमूल्य उपहार / ORGAN DONATION - A GIFT OF LIFE

O.R.B.O., AIIMS, 26588360, 26593444, www.orbo.org Helpline - 1060 (24 hrs service)



मेरा अस्पताल
My Hospital
meraaspatal.nhp.gov.in

All India Institute of Medical Sciences, New Delhi.

Division of pediatric Oncology

TREATMENT PROTOCOL FOR RETINOBLASTOMA

Name SONAMATE Father's name SURINDRA Age 3y Sex F POC NO.....family history.....

Squint/white reflex/diminishes vision/red eye/watering of eyes/Proptosis

Others.....

Unilateral/bilateral.....

MT..... HBsAg..... HIV.....

L Intraocular/Extraocular

R Intraocular/Extraocular

R FORB



Group Metastatic/Non metastatic

Group Metastatic/Non metastatic

Baseline workup/Investigations

USG.....

EUA.....

Indirect Ophthalmoscopy

.....

CT/MRI date & report RL

Large T2 Anterior lesion, extraocular extension ON involvement
intraocular & retinal segment involved

Review of imaging at radioconference :Yes/No

.....

Hb.....TLC.....Platelet.....ANC.....

SGOT/SGPT/S.Bil/SAP.....

MT..... HBsAg..... HIV.....

Care for
appetite
foundation

VI OC - 290/25

ब. रोग वि. कार्ड



UHID: 108573783
ABHA:
Dept No: 20250050103972

संख्या / Queue 36
कमरा / Room: 41
Unit-VI
RPC OPD

अनुभाग व दिन
Section and Day VI
बुधवार व शनिवार
Wednesday & Saturday

कमरा नंबर
Cabin No.

सोनामती सोनामती / SONAMATI

Dr. M Vanathi

S/O SURENDRA
3Y / M पुरुष
GUTHANI DIST SIWAN, BIHAR, INDIA

WED, SAT
बुध, शनि

Mob: 9781022154 General Rs. 0
New Patient



Registration time:
30/08/2025 10:42:00 AM

का एकक
Venkatesh's Unit

Name of the Patient	S/D/W	Sex	आयु Age	पता Address
---------------------	-------	-----	------------	----------------

दिनांक DATE	निदान DIAGNOSIS
----------------	--------------------

(R) ? RB. (L) ? Wal

उपचार Treatment

- c/o reddish yellow in (RE) x Since 4 months (May 2025)

On outside as (RE) ? RB - cataracts lens.

(on touch; light greenish) 2VH
cornea clear. Ac - Shallow lens - appen clear.

- As < cornea clear Ac - appen deep lens - appen clear

- Rn < yellowish glow, dense vit
glow on media clear PROPH: 1
vitreous retinal attached

(lightly emphysema)
VA < not follow light
follows light & object

Tap < (light) pup (mid dilator) (normal)



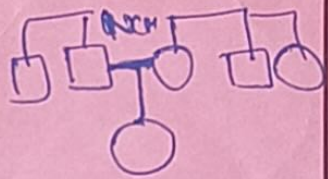

Wt / height 10kg / 100cm
Bw = 3kg / 100cm
No. of visits / 100cm

(RE) RB 1/2
2/3

HDEEV

Cycle no Date.....Wt.....BSA.....

Hb.....TLC.....ANC.....Platelets.....

SGOT.....SGPT.....S Bil.....Urea.....Creatinine.....

Drugs	Dose given	Day
VCR	0.3mg	D ₁
Carboplatin	280mg	D ₁
Etoposide	120mg	D ₁

① 4/11/25

G-CSF 50mg

D₃

D₄

D₅

D₆

D₇

Chemotherapy: checked by Administrated by

(Signature SR)

(Signature JR/SR)

Next visit.....

Cycle no Date.....Wt.....BSA.....

Hb.....TLC.....ANC.....Platelets.....

SGOT.....SGPT.....S Bil.....Urea.....Creatinine.....

Drugs	Dose given	Day
VCR		
Carboplatin		
Etoposide		

Next visit.....

Care for
appetite
foundation



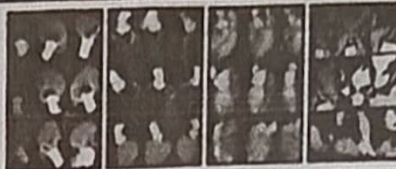

Patient Name: BABY SONAMATI	Center Name: A S HEALTH SQUARE
Age / Sex: 3 Y / F	Referred By: AIIMS
Patient ID: 56333	Date: 10/09/2025

CEMRI BRAIN WITH ORBIT

The pituitary gland, optic chiasm and bilateral parasellar regions appear normal.

The corpus callosum appears normal. Intracranial vascular structures in view are normal.

Paranasal sinuses and mastoid regions in view are unremarkable. No abnormal leptomeningeal or parenchymal enhancement is seen.

IMPRESSION: MR findings reveal :

- Well defined lobulated right intraocular homogeneously enhancing mass lesion in posterior segment arising from retina suggestive of retinoblastoma.

Please correlate clinically.


Dr. SANDEEP DUA
HOD Radiology
MBBS, MD

The above report is a professional opinion and needs to be correlated with clinical history and other relevant investigation for final diagnosis. If incase results are alarming or unexpected may be due to typographic errors, hence please contact within 7 days (K).

Care for appetite foundation

(A Unit of Superb Imaging)

Website: myhealthsquare.com * E-mail: info@myhealthsquare.com

For Appointments Please Call Ph.: 011-45317777, 011-45317716 * +91-9310971546

Kindly provide room in
Dharm Shala. Neph

Dr. NIKITA SINGH
SR Pediatrics Oncology
Dept. of Pediatrics Oncology
AIIMS, New Delhi

Adv.

- To meet Mr. Moinha for Accomodation.

8 ~~Ans~~
NCB, Daycare

B/L BMA + BMB + CSF from MCH-DC

- To give 1st cycle of HDCEV from MCH-DC.
- PET FDG-PET / CT.
- Re-discover MRI for chiasmatic involvement

4 Inj. VINCRISTINE 0.3mg iv SLOW PUSH
~~1/11/25~~ 1/11/25 grind on D1.

- Inj CARBOPLATIN 280mg/100ml NS iv over 1 hour on D1

- Inj ETOPOSIDE 120mg/300ml NS i over 2 hours on D₁ and D₂

- Inj: G-CSF 50 μ g s/c q 24H from D₃ till ANC recovery

Post chem

Syp EMSEI 5ml/2mg
5ml po q 8Hly x 3 days

T: DEXA 4mg
1/4 TAB po q 12H x 3 days.

